EUROPEAN RESPIRATORY journal

FLAGSHIP SCIENTIFIC JOURNAL OF ERS

Early View

Editorial

Confronting and mitigating the risk of COVID-19 Associated Pulmonary Aspergillosis (CAPA)

Darius Armstrong-James, Jonathan Youngs, Tihana Bicanic, Alireza Abdolrasouli, David W. Denning, Elizabeth Johnson, Varun Mehra, Tony Pagliuca, Brijesh Patel, Johanna Rhodes, Silke Schelenz, Anand Shah, Frank L. van de Veerdonk, Paul E. Verweij, P. Lewis White, Matthew C. Fisher

Please cite this article as: Armstrong-James D, Youngs J, Bicanic T, *et al.* Confronting and mitigating the risk of COVID-19 Associated Pulmonary Aspergillosis (CAPA). *Eur Respir J* 2020; in press (https://doi.org/10.1183/13993003.02554-2020).

This manuscript has recently been accepted for publication in the *European Respiratory Journal*. It is published here in its accepted form prior to copyediting and typesetting by our production team. After these production processes are complete and the authors have approved the resulting proofs, the article will move to the latest issue of the ERJ online.

Copyright ©ERS 2020. This article is open access and distributed under the terms of the Creative Commons Attribution Non-Commercial Licence 4.0.

Confronting and mitigating the risk of COVID-19 Associated Pulmonary Aspergillosis (CAPA)

Darius Armstrong-James^{1*}, Jonathan Youngs², Tihana Bicanic², Alireza Abdolrasouli³, David W. Denning⁴, Elizabeth Johnson⁵, Varun Mehra⁶, Tony Pagliuca⁶, Brijesh Patel⁷, Johanna Rhodes⁸, Silke Schelenz⁹, Anand Shah^{8,10}, Frank L. van de Veerdonk¹¹, Paul E. Verweij¹¹, P. Lewis White¹², Matthew C. Fisher^{8*}

¹ Department of Infectious Diseases, Imperial College London, London, UK

² Institute of Infection and Immunity, St George's University of London, United Kingdom

³ Department of Medical Microbiology, North West London Pathology, Imperial College Healthcare NHS Trust, London, UK

⁴ Faculty of Biology, Medicine and Health, The University of Manchester, National Aspergillosis Centre, Wythenshawe Hospital and Manchester Academic Health Science Centre, Manchester, UK

⁵ Mycology Reference Laboratory, Public Health England National Infection Service, Bristol, UK

⁶ Department of Haematological Medicine, Kings College Hospital NHS Foundation Trust, London, UK

⁷ Department of Surgery and Cancer, Faculty of Medicine, Imperial College London, UK

⁸ MRC Center for Global Infectious Disease Analysis, School of Public Health, Imperial College London, UK

⁹ Infection Sciences, Kings College Hospital NHS Foundation Trust, London, United Kingdom

¹⁰ Royal Brompton and Harefield NHS Foundation Trust, London, UK

Department of Medical Microbiology and Centre of Expertise in Mycology Radboudumc / CWZ, Radboud University Medical Centre, Nijmegen, NL

¹² Mycology Reference Laboratory, Public Health Wales Microbiology Cardiff, UK

^{*}Corresponding authors: DAJ (d.armstrong@imperial.ac.uk) and MCF (matthew.fisher@imperial.ac.uk)

The SARS-CoV-2 (COVID-19) virus causes a wide spectrum of disease in healthy individuals as well as those with common comorbidities (1). Severe COVID-19 is characterised acute respiratory distress syndrome (ARDS) secondary to viral pneumonitis, treatment of which may require mechanical ventilation or extracorporeal membrane oxygenation (ECMO) (2). Clinicians are alert to the possibility of bacterial co-infection as a complication of lower respiratory tract viral infection; for example a recent review found that 72% of patients with COVID-19 received antimicrobial therapy (3). However, the risk of fungal co-infection, in particular COVID-19 associated pulmonary aspergillosis (CAPA), remains underappreciated.

Fungal disease consistent with invasive aspergillosis (IA) has been observed with other severe Coronaviruses such as Severe Acute Respiratory Syndrome (SARS-CoV-2003) (4, 5) and Middle East Respiratory Syndrome (MERS-CoV) (6). From the outset of the COVID-19 pandemic, there were warning signs of secondary invasive fungal infection; *Aspergillus flavus* was isolated from the respiratory tract from one of 99 patients in the first COVID-19 cohort from Wuhan to be reported in any detail (2) and *Aspergillus* spp. were isolated from 2/52 (3.8%) of a subsequent cohort of critically unwell patients from this region (7). More recently, retrospective case series from Belgium (8), France (9), The Netherlands (10) and Germany (11) have reported evidence of CAPA in an alarming 20-35% of mechanically ventilated patients.

Coronavirus-associated pulmonary aspergillosis (CAPA)

Influenza-associated pulmonary aspergillosis (IAPA) presents a known risk to critically unwell patients with influenza (12-14) and the clinical course of COVID-19 shows many features that are shared with severe influenza infection. These include ARDS, lymphopenia, bilateral pulmonary infiltrates, systemic pro-inflammatory cytokine responses and sepsis leading to multiple organ failure (14, 15). It is therefore reasonable to suspect that patients with severe COVID-19 may be similarly susceptible to IA. Corticosteroid use is an important acquired immunological risk factor for IAPA (16) and, during the SARS-2003 epidemic, there were case reports of patients developing SARS-associated IA after corticosteroid use (5). Corticosteroid use has been reported in hospitalised patients with COVID-19 (1) and may further contribute to the risk of CAPA. Importantly, the recent finding by the UK RECOVERY trial (ISRCTN50189673) (17) of a one- third mortality reduction conferred by

dexamethasone in ventilated patients with Covid-19, while leading to a crucial new therapeutic avenue, may increase the risk of patients acquiring CAPA and emphasises the need for enhanced fungal surveillance.

Table 1 summarises individual patient-level data in 33 cases of CAPA that have been reported to date. The median age of cases is 70 (IQR 57-75), of whom only 2 (6%) had an EORTC host factor. Of these 16 (48%) had exposure to inhaled or systemic corticosteroids, 10 (30%) diabetes and 9 (27%) underlying chronic lung disease; chronic obstructive pulmonary disease (n=5), asthma (n=3), bullous emphysema (n=1), pulmonary fibrosis (n=1) and post-radiotherapy for non-small-cell lung cancer (n=1). CAPA was diagnosed a median 5.5 days (IQR 4.3-9) after ICU admission and 21 (63.6%) of patients had died at the time of publication. This mortality is in excess of most cohorts of ventilated patients with COVID-19, as a comparison in the UK ISARIC cohort 618/1658 (37%) of ventilated patients had died by the time of publication (17% discharged and 46% still receiving care) (18).

IA is difficult to diagnose in critically unwell patients without traditional host factors because radiological changes are usually non-specific (e.g. infiltrates, consolidation or nodules), with features such as halo sign, air-crescent sign or cavitation being rare (19). For these reasons Schauwvlieghe et al. developed the modified AspICU criteria to help diagnose IAPA which (in the absence of histology) essentially relies on mycological evidence of Aspergillus spp. in the form of a positive bronchoalveolar lavage (BAL) culture or positive galactomannan (GM) in serum/BAL. Applying these modified AspICU criteria (13), five cases of CAPA in Table 1 were 'proven', 11 'putative' and 17 might be considered putative but with caveats which have been described in the table. For example, in many cases a tracheal aspirate, rather than BAL, provided the only mycological evidence of IA (in the absence of tracheobronchitis/cavitation). There should therefore be caution about over-estimating the incidence of CAPA from such case series, which may include some patients with Aspergillus colonisation or contamination only. In the study by Alanio et al. (9) which reported evidence of CAPA in 9/27 (33%) of ventilated patients who underwent BAL/ tracheal aspirate (TA), one case was defined based on on a BAL GM of 0.89 (below the usual cut-off of 1.0), two based on TA rather than BAL culture, one based on a serum GM of 0.51 (cut-off being 0.50) and in four cases BAL culture was positive but BAL GM negative, which suggests a lack of tissue invasion. Indeed, of seven cases that were not treated with

antifungals, five survived. Accordingly, larger, prospective, multi-site studies are needed to refine the AspICU criteria for patients with COVID-19, as well as to estimate incidence and the impact of CAPA on survival (20, 21).

Diagnosis and risk of CAPA

Bearing these observations in mind, we argue that critically ill patients with COVID-19 and progressive features should be screened for CAPA. We acknowledge that acquiring and handling clinical samples for microbiology is very challenging given the Hazard Group 3 (HG3) rating of the SARS-CoV-2 virus, alongside an overburdened critical care service (22).

Ideally, screening for CAPA entails using a combination of CT chest imaging and *Aspergillus* antigen tests on BAL and serum including galactomannan (GM) ELISA or lateral-flow tests (23), or Aspergillus PCR (24). Whilst characteristic CT features of IA such as nodules with halo sign were seen in 17.6% of severely ill COVID-19 patients, they were not confirmed to be IPA (25). Given the lack of typical IA features on CT in IAPA, the absence of classical findings such as cavitation should not be used to exclude CAPA, however their presence can help support the diagnosis and reduce the burden of evidence placed on mycological investigations.

In a study of 26 ICU patients that were diagnosed with proven (non-CAPA/IAPA) IPA post-mortem, serum GM had only 25% sensitivity in those that were not neutropenic (vs 70% in neutropenic patients) (26). In contrast, BAL GM was 88-90% sensitive in both groups. In the IAPA study by Schauwvlieghe *et al.* (13) serum GM testing performed better with 20/31 (65%) of cases positive, however BAL GM remained superior at 67/76 (88%). In CAPA cases reported to date (**Table 1**), BAL culture and GM had a sensitivity of 72.7% and 66.7% respectively, but serum GM was positive in only 6/28 (21.4%). Moreover, of the five cases of proven CAPA reported to date, four were serum GM negative [**Table 1**; (8)], indicating that serum GM test performance might be inferior in diagnosing CAPA. Therefore, bronchoscopy, including tracheobronchial inspection and BAL sampling for culture and GM should be the diagnostic gold standards whenever CAPA is suspected, providing this is compatible with local infection prevention and control guidance for aerosol-generating procedures. A positive BAL GM (index >1.0) would be indicative of CAPA, whereas if the index is <0.5, CAPA is

much less likely (26). A positive serum GM result (≥ 0.5) would be highly suspicious for CAPA but a negative result should not be used to exclude the diagnosis. Novel lateral-flow antigen tests may represent a locally implementable alternative to GM ELISA in the CL3 laboratory, but currently require validation in ICU patients without EORTC host factors including COVID-19 (23). An *Aspergillus*-specific PCR test (24) may also be helpful and if positive could also lead to the application of molecular testing for the recognised markers of clinically or environmentally-derived azole-resistance (27).

A (1-3)-β-D-glucan (BDG) test on a serum sample is an easily obtained, early screening test when there is a suspicion of IPA. Although performance might be superior to serum *Aspergillus* antigen testing for the detection of IPA in the ICU (28), BDG negativity cannot be used to rule out infection, with a 77% sensitivity determined across a heterogeneous population of IA patients, and performance in CAPA as yet to be determined. BDG positivity can occur due to a number of reasons in this patient cohort, however serial positive tests increases specificity and should prompt a diagnostic work-up including CT and bronchoscopy and testing for *Aspergillus* antigen as outlined above (29). While initiating antifungal treatment pre-emptively based on of BDG positivity may be an improvement on empirical therapy, every effort should be made to utilise other more specific diagnostic tests to complement the BDG result.

Current guidelines advise against routine diagnostic bronchoscopy due to the risk of aerosol generation; recommending it only in patients in whom nasopharyngeal cultures are negative and BAL sampling will change clinical management (30). In practice many patients with suspected CAPA undergo endotracheal sampling or non-directed BAL sampling only, and it is important that any case definition proposed for CAPA reflects this reality. To acknowledge this, we propose a screening and diagnostic algorithm for CAPA, which has clinical (respiratory) deterioration and/or positive Aspergillus sputum, or tracheal aspirate culture as its entry point (**Figure 1**). Although the host risk factors and clinical characteristics of CAPA are not yet understood, those individuals fulfilling the criteria for proven or probable aspergillosis (13, 14) should then be treated according to current guidelines (31, 32). Importantly, now that adjunctive use of dexamethasone is likely to become widespread in the

treatment of patients with severe Covid-19 (17), intensified screening for IA is indicated to study the possible association between corticosteroid usage and CAPA.

Finally, the use of immunomodulatory drugs such as Anakinra (recombinant IL-1Ra), Tocilizumab (anti-IL6) and Janus kinase (JAK) inhibitors, currently undergoing trials for COVID19, may also predispose patients to CAPA. There is also an increased risk of *Aspergillus* exposure for patients who are treated in hospital wards or makeshift 'hospital' facilities that do not meet ICU specifications for appropriate room ventilation and air changes. It is also worth bearing in mind that pulmonary aspergillosis could develop into a chronic cavitary disease in a subset of patients, perhaps in those developing post-COVID19 pulmonary fibrosis. For these reasons, clinicians following up patients manifesting chronic respiratory problems following their primary COVID-19 infection should bear in mind longer-term fungal complications.

Conclusions

Fungal infections present an additional threat in the challenging task of managing COVID-19 patients in outbreak conditions. The pandemic of SARS-CoV-2 virus will undoubtedly involve CAPA, and the use of immunomodulatory therapy and impact of overburdened critical care services during this pandemic may exaggerate its impact. More research is needed on the epidemiology and diagnosis of CAPA in patients with COVID-19, a need that is partially met as ongoing prospective multi-site clinical studies are extended to include this cohort (e.g. AspiFlu (20)) or are launched (CAPA (21)) in response to pandemic COVID-19.

REFERENCES

- 1. Zhou F, Yu T, Du R, Fan G, Liu Y, Liu Z, Xiang J, Wang Y, Song B, Gu X, Guan L, Wei Y, Li H, Wu X, Xu J, Tu S, Zhang Y, Chen H, Cao B. Clinical course and risk factors for mortality of adult inpatients with COVID-19 in Wuhan, China: a retrospective cohort study. *Lancet* 2020.
- 2. Chen N, Zhou M, Dong X, Qu J, Gong F, Han Y, Qiu Y, Wang J, Liu Y, Wei Y, Xia J, Yu T, Zhang X, Zhang L. Epidemiological and clinical characteristics of 99 cases of 2019 novel coronavirus pneumonia in Wuhan, China: a descriptive study. *Lancet* 2020; 395: 507-513.
- 3. Rawson TM, Moore LSP, Zhu N, Ranganathan N, Skolimowska K, Gilchrist M, Satta G, Cooke G, Holmes A. Bacterial and fungal co-infection in individuals with coronavirus: A rapid review to support COVID-19 antimicrobial prescribing. *Clin Infect Dis* 2020.
- 4. Hwang DM, Chamberlain DW, Poutanen SM, Low DE, Asa SL, Butany J. Pulmonary pathology of severe acute respiratory syndrome in Toronto. *Mod Pathol* 2005; 18: 1-10.
- 5. Wang H, Ding Y, Li X, Yang L, Zhang W, Kang W. Fatal aspergillosis in a patient with SARS who was treated with corticosteroids. *N Engl J Med* 2003; 349: 507-508.

- 6. Milne-Price S, Miazgowicz KL, Munster VJ. The emergence of the Middle East respiratory syndrome coronavirus. *Pathog Dis* 2014; 71: 121-136.
- 7. Yang X, Yu Y, Xu J, Shu H, Xia J, Liu H, Wu Y, Zhang L, Yu Z, Fang M, Yu T, Wang Y, Pan S, Zou X, Yuan S, Shang Y. Clinical course and outcomes of critically ill patients with SARS-CoV-2 pneumonia in Wuhan, China: a single-centered, retrospective, observational study. *Lancet Respir Med* 2020.
- 8. Rutsaert L, Steinfort N, Van Hunsel T, Bomans P, Naesens R, Mertes H, Dits H, Van Regenmortel N. COVID-19-associated invasive pulmonary aspergillosis. *Ann Intensive Care* 2020; 10: 71.
- 9. Alanio A, Delliere S, Fodil S, Bretagne S, Megarbane B. Prevalence of putative invasive pulmonary aspergillosis in critically ill patients with COVID-19. *Lancet Respir Med* 2020; 8: e48-e49.
- 10. van Arkel ALE, Rijpstra TA, Belderbos HNA, van Wijngaarden P, Verweij PE, Bentvelsen RG. COVID-19 Associated Pulmonary Aspergillosis. *Am J Respir Crit Care Med* 2020.
- 11. Koehler P, Cornely OA, Bottiger BW, Dusse F, Eichenauer DA, Fuchs F, Hallek M, Jung N, Klein F, Persigehl T, Rybniker J, Kochanek M, Boll B, Shimabukuro-Vornhagen A. COVID-19 associated pulmonary aspergillosis. *Mycoses* 2020; 63: 528-534.
- 12. Wauters J, Baar I, Meersseman P, Meersseman W, Dams K, De Paep R, Lagrou K, Wilmer A, Jorens P, Hermans G. Invasive pulmonary aspergillosis is a frequent complication of critically ill H1N1 patients: a retrospective study. *Intensive Care Med* 2012; 38: 1761-1768.
- 13. Schauwvlieghe A, Rijnders BJA, Philips N, Verwijs R, Vanderbeke L, Van Tienen C, Lagrou K, Verweij PE, Van de Veerdonk FL, Gommers D, Spronk P, Bergmans D, Hoedemaekers A, Andrinopoulou ER, van den Berg C, Juffermans NP, Hodiamont CJ, Vonk AG, Depuydt P, Boelens J, Wauters J, Dutch-Belgian Mycosis study g. Invasive aspergillosis in patients admitted to the intensive care unit with severe influenza: a retrospective cohort study. *Lancet Respir Med* 2018; 6: 782-792.
- 14. van de Veerdonk FL, Kolwijck E, Lestrade PP, Hodiamont CJ, Rijnders BJ, van Paassen J, Haas PJ, Oliveira Dos Santos C, Kampinga GA, Bergmans DC, van Dijk K, de Haan AF, van Dissel J, van der Hoeven HG, Verweij PE, Dutch Mycoses Study G. Influenza-Associated Aspergillosis in Critically Ill Patients. *Am J Respir Crit Care Med* 2017.
- 15. Crum-Cianflone NF. Invasive Aspergillosis Associated With Severe Influenza Infections. *Open Forum Infect Dis* 2016; 3: ofw171.
- 16. Donnelly JP, Chen SC, Kauffman CA, Steinbach WJ, Baddley JW, Verweij PE, Clancy CJ, Wingard JR, Lockhart SR, Groll AH, Sorrell TC, Bassetti M, Akan H, Alexander BD, Andes D, Azoulay E, Bialek R, Bradsher RW, Bretagne S, Calandra T, Caliendo AM, Castagnola E, Cruciani M, Cuenca-Estrella M, Decker CF, Desai SR, Fisher B, Harrison T, Heussel CP, Jensen HE, Kibbler CC, Kontoyiannis DP, Kullberg BJ, Lagrou K, Lamoth F, Lehrnbecher T, Loeffler J, Lortholary O, Maertens J, Marchetti O, Marr KA, Masur H, Meis JF, Morrisey CO, Nucci M, Ostrosky-Zeichner L, Pagano L, Patterson TF, Perfect JR, Racil Z, Roilides E, Ruhnke M, Prokop CS, Shoham S, Slavin MA, Stevens DA, Thompson GR, Vazquez JA, Viscoli C, Walsh TJ, Warris A, Wheat LJ, White PL, Zaoutis TE, Pappas PG. Revision and Update of the Consensus Definitions of Invasive Fungal Disease From the European Organization for Research and Treatment of Cancer and the Mycoses Study Group Education and Research Consortium. Clin Infect Dis 2019.
- 17. Recovery. Recovery: Randomised Evaluation of Covid-19 Therapy. 2020 [cited 2020 17th June].

 Available from: https://www.recoverytrial.net/files/recovery_dexamethasone_statement_160620_final.pdf.
- 18. Docherty AB, Harrison EM, Green CA. Features of 16,749 hospitalised UK patients with COVID-19 using the ISARIC WHO Clinical Characterisation Protocol. *medRxiv* 2020.
- 19. Blot SI, Taccone FS, Van den Abeele AM, Bulpa P, Meersseman W, Brusselaers N, Dimopoulos G, Paiva JA, Misset B, Rello J, Vandewoude K, Vogelaers D, Asp ICUSI. A clinical algorithm to diagnose invasive pulmonary aspergillosis in critically ill patients. *Am J Respir Crit Care Med* 2012; 186: 56-64.
- 20. Youngs J, Bicanic T. SRCTN51287266; Aspergillosis in patients with severe influenza or coronavirus. [serial online] 2019. Available from: https://doi.org/10.1186/ISRCTN51287266

- 21. van de Veerdonk FL, Bruggerman R, Wauters J, Janssen J, Kullberg BJ, Rijnders B, Verweij PE. Dutch-=Belgian Mycosis Study Group: CAPA. [serial online] 2020. Available from: https://data.castordc.com/
- 22. England PH. Guidance: COVID-19 safe handling and processing for samples in laboratories. 2020 2nd June 2020 [cited 2020 16th June 2020]. Available from: https://www.gov.uk/government/publications/wuhan-novel-coronavirus-guidance-for-clinical-diagnostic-laboratories/wuhan-novel-coronavirus-handling-and-processing-of-laboratory-specimens.
- 23. Heldt S, Hoenigl M. Lateral Flow Assays for the Diagnosis of Invasive Aspergillosis: Current Status. *Curr Fungal Infect Rep* 2017; 11: 45-51.
- 24. Barnes RA, White PL, Morton CO, Rogers TR, Cruciani M, Loeffler J, Donnelly JP. Diagnosis of aspergillosis by PCR: Clinical considerations and technical tips. *Med Mycol* 2018; 56: 60-72.
- 25. Li Y, Xia L. Coronavirus Disease 2019 (COVID-19): Role of Chest CT in Diagnosis and Management. *AJR Am J Roentgenol* 2020: 1-7.
- 26. Meersseman W, Lagrou K, Maertens J, Wilmer A, Hermans G, Vanderschueren S, Spriet I, Verbeken E, Van Wijngaerden E. Galactomannan in bronchoalveolar lavage fluid: a tool for diagnosing aspergillosis in intensive care unit patients. *Am J Respir Crit Care Med* 2008; 177: 27-34.
- 27. Verweij PE, Snelders E, Kema GHJ, Mellado E, Melchers WJG. Azole resistance in Aspergillus fumigatus: a side-effect of environmental fungicide use? *Lancet Infect Dis* 2009; 9: 789-795.
- 28. Lahmer T, Neuenhahn M, Held J, Rasch S, Schmid RM, Huber W. Comparison of 1,3-beta-d-glucan with galactomannan in serum and bronchoalveolar fluid for the detection of Aspergillus species in immunosuppressed mechanical ventilated critically ill patients. *J Crit Care* 2016; 36: 259-264.
- 29. De Vlieger G, Lagrou K, Maertens J, Verbeken E, Meersseman W, Van Wijngaerden E. Beta-D-glucan detection as a diagnostic test for invasive aspergillosis in immunocompromised critically ill patients with symptoms of respiratory infection: an autopsy-based study. *J Clin Microbiol* 2011; 49: 3783-3787.
- 30. Wahidi MM, Shojaee S, Lamb CR, Ost D, Maldonado F, Eapen G, Caroff DA, Stevens MP, Ouellette DR, Lilly C, Gardner DD, Glisinski K, Pennington K, Alalawi R. The Use of Bronchoscopy During the COVID-19 Pandemic: CHEST/AABIP Guideline and Expert Panel Report. *Chest* 2020.
- 31. Patterson TF, Thompson GR, 3rd, Denning DW, Fishman JA, Hadley S, Herbrecht R, Kontoyiannis DP, Marr KA, Morrison VA, Nguyen MH, Segal BH, Steinbach WJ, Stevens DA, Walsh TJ, Wingard JR, Young JA, Bennett JE. Practice Guidelines for the Diagnosis and Management of Aspergillosis: 2016 Update by the Infectious Diseases Society of America. *Clin Infect Dis* 2016; 63: e1-e60.
- 32. Ullmann AJ, Aguado JM, Arikan-Akdagli S, Denning DW, Groll AH, Lagrou K, Lass-Florl C, Lewis RE, Munoz P, Verweij PE, Warris A, Ader F, Akova M, Arendrup MC, Barnes RA, Beigelman-Aubry C, Blot S, Bouza E, Bruggemann RJM, Buchheidt D, Cadranel J, Castagnola E, Chakrabarti A, Cuenca-Estrella M, Dimopoulos G, Fortun J, Gangneux JP, Garbino J, Heinz WJ, Herbrecht R, Heussel CP, Kibbler CC, Klimko N, Kullberg BJ, Lange C, Lehrnbecher T, Loffler J, Lortholary O, Maertens J, Marchetti O, Meis JF, Pagano L, Ribaud P, Richardson M, Roilides E, Ruhnke M, Sanguinetti M, Sheppard DC, Sinko J, Skiada A, Vehreschild M, Viscoli C, Cornely OA. Diagnosis and management of Aspergillus diseases: executive summary of the 2017 ESCMID-ECMM-ERS guideline. Clinical microbiology and infection: the official publication of the European Society of Clinical Microbiology and Infectious Diseases 2018; 24 Suppl 1: e1-e38.

 Table 1. Summary of reported cases of COVID-19 associated pulmonary aspergillosis (CAPA)

										Onset days				
Setting [ref]	Age	Sex	IA risk factors	Radiology	BAL culture	TA culture	BAL GM	Serum GM	Other diagnostics	post ICU	EORTC status	Mod AspICU status	Treatment	Outcome
ICU, Cologne, Germany [1] ICU, Cologne,	62	F	Ex smoker, moderate COPD, inhaled steroids	Ground-glass opacities, crazy paving, peripheral nodular consolidation Ground-glass opacities, occasional	A. fumigatus	NR	(+) >2.5	(-)	BAL PCR A. fumigatus	NR	No host factor ^a	Putative	V	Died
Germany [1]	70	М	Ex smoker Diabetes, systemic	nodules Ground-glass opacities, nodular	(-)	NR	(+) >2.5	(+) 0.7	BAL PCR A. fumigatus	NR	No host factor	Putative	1	Died
ICU, Cologne, Germany [1]	54	М	corticosteroids 0.4 mg/kg/d x 13 days Smoker, bullous	infiltrates with cavities, air crescent sign	(-)	A. fumigatus	(+) >2.5	(-)	BAL PCR A. fumigatus	NR	No host factor	Putative Putative only if TA	C, V	Alive
ICU, Cologne, Germany [1] ICU, Cologne,	73	М	emphysema, severe COPD, inhaled steroids	Ground-glass opacities, occasional nodules, known bullous emphysema Ground-glass opacities, crazy paving, central and peripheral consolidation,	ND	A. fumigatus	ND	(-)	TA PCR A. fumigatus	NR	No host factor	considered equivalent to BAL	V	Died
Germany [1]	54	F	None	smaller nodular infiltrates "typical signs for COVID-19	ND	(-)	ND	(+) 2.7, 1.3	TA PCR (-)	NR	No host factor	Putative	C, V	Alive
ICU, Munich, Germany [2]	80	М	Pulmonary fibrosis	pneumonia but no specific signs for IPA" "typical signs for COVID-19	A. fumigatus	NR	(+) >6	(+) 1.5		5	No host factor	Putative	L-AmB	Died
ICU, Munich, Germany [2]	70	М	None	pneumonia but no specific signs for IPA"	A. fumigatus	NR	(+) >6	(-)	TA PCR A. fumigatus	6	No host factor	Putative Putative only if TA	L-AmB	Died
ICU, Paris, France [3]	74	М	Myelodysplastic syndrome Dexamethasone	NR	ND	A. fumigatus	ND	(-) x2	x2, TA GM (-) x 1, BDG and serum PCR (-) x2 BAL PCR (-), Serum	4	No host factor	considered equivalent to BAL Putative only if BAL	None	Died
ICU, Paris, France [4]	53	М	20mg/d days 1-5, 10mg/d days 6-10	"Typical COVID-19"	(-)	NR	(-) 0.89	(-)	PCR: (-), BDG (+) > 500	NR	No host factor	GM cut-off lowered to > 0.8 Putative but note	None	Alive
ICU, Paris, France [4]	59	F	Diabetes Dexamethasone	"Typical COVID-19"	A. fumigatus	NR	(-)	(-)	BAL PCR (-), Serum PCR (-)	NR	No host factor	BAL culture (+) but BAL GM (-) Putative only if TA	None	Alive
ICU, Paris, France [4]	69	F	20mg/d days 1-5, 10mg/d days 6-10 Diabetes.	"Typical COVID-19"	ND	A. fumigatus	ND	(-)	TA PCR A. fumigatus, Serum PCR (-), BDG (-)	NR	No host factor	considered equivalent to BAL	None	Alive
ICU, Paris, France [4]	63	F	Dexamethasone 20mg/d days 1-5, 10mg/d days 6-10	"Typical COVID-19"	(-)	NR	(-)	(+) 0.51	BAL PCR (-), BDG (+) 105	NR	No host factor	Putative but relies on serum GM of only 0.51 Putative but note	None	Died
ICU, Paris, France [4]	43	М	Asthma, corticosteroids Diabetes.	"Typical COVID-19"	A. fumigatus	NR	(-)	(-)	BAL PCR (-), Serum PCR (-), BDG (-)	NR	No host factor	BAL culture (+) but BAL GM (-)	None	Alive
ICU, Paris, France [4]	79	М	Dexamethasone 20mg/d days 1-5, 10mg/d days 6-10 Asthma,	"Typical COVID-19", segmental lung atelectasis	A. fumigatus	NR	(-)	(-)	BAL PCR A. fumigatus, Serum PCR (-), BDG (-)	NR	No host factor	Putative but note BAL culture (+) but BAL GM (-)	None	Alive
ICU, Paris, France [4]	77	М	Dexamethasone 20mg/d days 1-5, 10mg/d days 6-10 Diabetes.	"Typical COVID-19", emphysema	A. fumigatus	NR	(+) 3.9	(-)	BAL PCR <i>A. fumigatus,</i> Serum PCR (-), BDG (+) 135	NR	No host factor	Putative	V	Died
ICU, Paris, France [4]	75	F	Dexamethasone 20mg/d days 1-5, 10mg/d days 6-10	"Typical COVID-19"	A. fumigatus	NR	(-)	(-)	BAL PCR, A. fumigatus, Serum PCR (-), BDG (+) 450	NR	No host factor	Putative but note BAL culture (+) but BAL GM (-)	С	Died
ICU, Paris, France [4]	47	М	Myeloma, corticosteroids	"Typical COVID-19", one peripheral nodule	ND	A. fumigatus	ND	(-)	TA PCR A. fumigatus, Serum PCR (-), BDG (-)	NR	Probable	Putative only if TA considered equivalent to BAL	None	Died
ICU, Graz,			Moderate COPD, steroid inhaler, obstructive sleep	Ground-glass opacities, crazy paving, reversed halo sign. Progression of the		А.						Putative only if TA considered		
Austria [5] ICU, Antwerp,	70		apnoea, diabetes	bilateral infiltrates on day 2 CXR.	ND ND	fumigatus A. flavus	ND ND	(-)	TA LFD (+), BDG (-)	3 9	No host factor	equivalent to BAL Putative only if TA	V	Died
Belgium [6]	86	М	None	טאו	טא	A. IIdVUS	טא	(-)		9	No host factor	considered	None	Died

												equivalent to BAL		
ICU, Antwerp, Belgium [6]	38	М	None	"(+)"	A. fumigatus	NR	(+) > 2.8	(-)	Histology from bronchoscopy (+)	6	Proven	Proven	V, I	Alive
ICU, Antwerp, Belgium [6]	62	М	Diabetes	ND	A. fumigatus	NR	(+) > 2.0	(-)	Histology from bronchoscopy (+)	16	Proven	Proven	V	Died
ICU, Antwerp, Belgium [6]	73	М	Diabetes Diabetes, chronic	ND	A. fumigatus	NR	(+) > 2.8	(-)	Histology from bronchoscopy (+)	5	Proven	Proven	V	Alive
ICU, Antwerp, Belgium [6]	77	М	corticosteroids for pemphigus foliaceous	ND	A. fumigatus	NR	(+) 2.79	(-)	Histology from bronchoscopy (+)	2	Proven	Proven	V	Alive
ICU, Antwerp, Belgium [6]	55	М	HIV (CD4 count > 250, viral load < 20) copies).	ND	(-)	NR	(-)	(+) 0.8	Histology from bronchoscopy (-)	13	No host factor	Putative but relies on serum GM of only 0.8	V, I	Died
ICU, Antwerp,	55	IVI	copies).	ND	(-) A.	INIX	(-)	(+) 0.6	bronchoscopy (-)	13	INO HOST TACTOR	Offig 0.6	V , I	Died
Belgium [6]	75	M	AML with IPA 2012	ND	fumigatus	NR	(+) 2.63	ND		8	No host factor Probable if steroid	Putative	V	Died
ICU, Breda, The Netherlands [7]	83	М	Prednisolone 0.13 mg/kg/d x 28 days for cardiomyopathy Severe COPD, Post RT	NR	ND	A. fumigatus	ND	(-)		3	requirement reduced to < 0.3mg/kg/d	Putative only if TA considered equivalent to BAL	V + A, or L-AmB	Died
ICU, Breda, The Netherlands [7]	67	M	for NSCLC 2014, Prednisolone 0.37 mg/kg/d x 2 days	NR	ND	A. fumigatus	ND	ND		3	No host factor	Putative only if TA considered equivalent to BAL	V + A, or L-AmB	Died
ICU, Breda, The					A.				Mucoid white sputum left bronchus at				V + A, or	
Netherlands [7] ICU, Breda, The	75	М	Moderate COPD	NR	fumigatus	NR	(+) 4.0	ND	bronchoscopy	5	No host factor	Putative	L-AmB V + A. or	Died
Netherlands [7] ICU, Breda,	43	М	None	NR	(-)	NR	(+) 3.8	(-)		14	No host factor	Putative	L-AmB	Alive
The Netherlands [7]	57	М	Asthma, inhaled steroids	NR	A. fumigatus	NR	(+) 1.6	(-)		5	No host factor	Putative	V + A, or L-AmB	Died
ICU, Breda, The						A.						Putative only if TA considered	V + A, or	
Netherlands [7]	58	М	None	NR Pleural effusions, alveolar	ND	fumigatus	ND	ND		28	No host factor	equivalent to BAL Putative only if TA	L-AmB	Alive
ICU, Paris, France [8]	80	М	None	condensation, ground-glass opacities, pulmonary cysts Interstitial opacities with right upper	ND	A. flavus	ND	ND	Lung histology from PM	NR	No host factor	considered equivalent to BAL	V, I	Died
ICU, Milan, Italy [9]	73	М	Diabetes	lobe focal consolidation which progressively worsened	A. fumigatus	NR	ND Of the	(+) 8.6	(+), PM tissue PCR Aspergillus spp	9	Proven	Proven	L-AmB	Died
	Medi an (IQR	N = M			Of the 22 with BAL n		Of the 21 with BAL GM n = (+),	Of the 28 with serum GM n = (+),		Median			N = treated	
Summary	()	(%)		Of the 19 with details reported	= (+), (%)		(%)	(%)		(IQR)			(%)	N = died (%)
	70 (57-	26/ 33	EORTC Host factor 2(6%), inhaled/systemic steroid exposure 16(48%), diabetes 10(30%), chronic lung	Nodules 6 (31.6%), cavity/ halo-sign 2						5.5	Proven (5), Probable (1), No host factor	Proven (5), Putative (11), Putative with		
	75)	(79)	disease 9(27%)	(10.5%)	16 (72.7)		14 (66.7)	6 (21.4)		(4.3-9)	(27)	caveats (17)	24 (72.7)	21 (63.6)

75) (79) disease 9(27%) (10.5%) 16 (72.7) 14 (66.7) 6 (21.4) (4.3-9) (27) caveats (17) 24 (72.7) 21 (63.6)

A, Anidulafungin. BAL, Bronchoalveolar lavage. BDG, Beta-d-glucan. C, Caspofungin. GM, Galactomannan. IA, Invasive Aspergillosis. I, Isavuconazole. L-AmB, Liposomal Amphotericin B. LFD, Aspergillus lateral-flow device. NSCLC, non-small-cell lung cancer. RT, radiotherapy. PCR
Polymerase chain reaction. PM, post-mortem. TA, Tracheal Aspirate. V, Voriconazole. EORTC, Consensus Definitions of Invasive Fungal Disease From the European Organization for Research and Treatment of Cancer. BAL GM (+) ≥1.0, Serum GM (+) ≥ 0.5.

a. Under EORTC criteria without histological evidence of 'proven' IPA a patient host factor (e.g. recent neutropenia, haematological malignancy) is required to meet the 'probable'/possible' definition. Corticosteroids must be given at ≥0.3 mg/kg for ≥3 weeks to classify as a host

Table 1 References

- 1. Koehler P, Cornely OA, Böttiger BW, et al. COVID-19 Associated Pulmonary Aspergillosis. Mycoses **2020**; :1–7.
- 2. Lahmer T, Rasch S, Spinner C, Geisler F, Schmid RM HW. Invasive pulmonary aspergillosis in severe COVID-19 pneumonia. Clin Microbiol Infect **2020**;
- 3. Blaize M, Mayaux J, Nabet C, Lampros A, Marcelin A-G TM. Fatal invasive aspergillosis and coronavirus disease in an immunocompetent patient. Emerg Infect Dis **2020**; Available at: https://doi.org/10.3201/eid2607.201603.
- 4. Alanio A, Dellière S, Fodil S, Bretagne S, Mégarbane B. Prevalence of putative invasive pulmonary aspergillosis in critically ill patients with COVID-19. Lancet Respir Med **2020**; 8:10–11. Available at: https://linkinghub.elsevier.com/retrieve/pii/S221326002030237X.
- 5. Prattes J, Valentin T, Hoenigl M, Talakic E, Reisinger AC, Eller P. Invasive pulmonary aspergillosis complicating COVID-19 in the ICU A case report. Med Mycol Case Rep **2020**; :1–4. Available at: https://doi.org/10.1016/j.mmcr.2020.05.001.
- 6. Rutsaert L, Steinfort N, Van Hunsel T, et al. COVID-19-associated invasive pulmonary aspergillosis. Ann Intensive Care **2020**; 10:71. Available at: http://www.ncbi.nlm.nih.gov/pubmed/32488446.
- 7. van Arkel ALE, Rijpstra TA, Belderbos HNA, van Wijngaarden P, Verweij PE, Bentvelsen RG. COVID-19 Associated Pulmonary Aspergillosis. Am J Respir Crit Care Med **2020**; :1–10. Available at: https://doi.org/10.1164/rccm.202004-1038LE.
- 8. Lescure FX, Bouadma L, Nguyen D, et al. Clinical and virological data of the first cases of COVID-19 in Europe: a case series. Lancet Infect Dis **2020**; 2:697–706.
- 9. Antinori S, Rech R, Galimberti L, et al. Invasive pulmonary aspergillosis complicating SARS-CoV-2 pneumonia: A diagnostic challenge. Travel Med Infect Dis **2020**; :101752. Available at: http://www.ncbi.nlm.nih.gov/pubmed/32470620%0Ahttp://www.pubmedcentral.nih.gov/articlerender.fcgi?artid=PMC7255262.

Figure 1: Proposed screening and diagnostic algorithm for COVID-19 Associated Pulmonary Aspergillosis (CAPA)

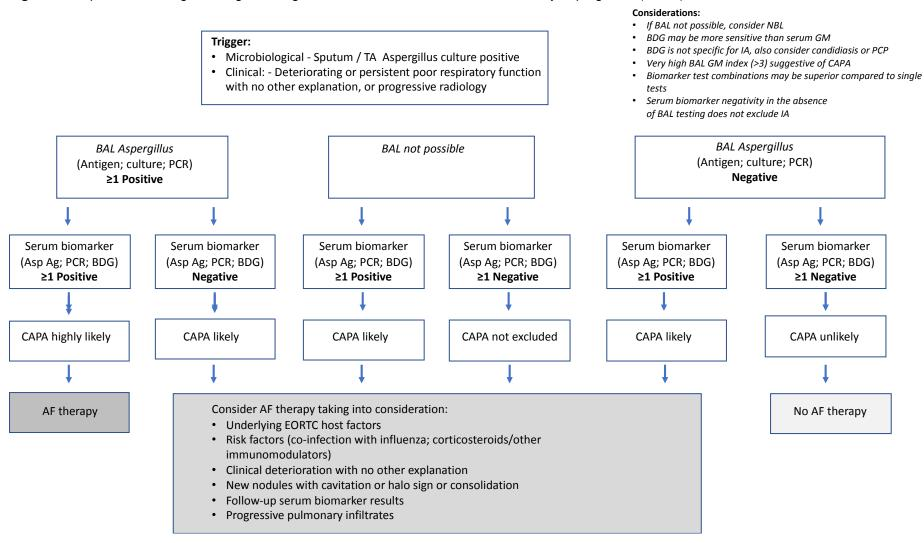

Notes: BAL- Bronchoalveolar lavage; BDG- (1-3)-β-D-glucan; TA- tracheal aspirate; Aspergillus antigen (Asp Ag)- GM ELISA or lateral-flow antigen; AF-Antifungal